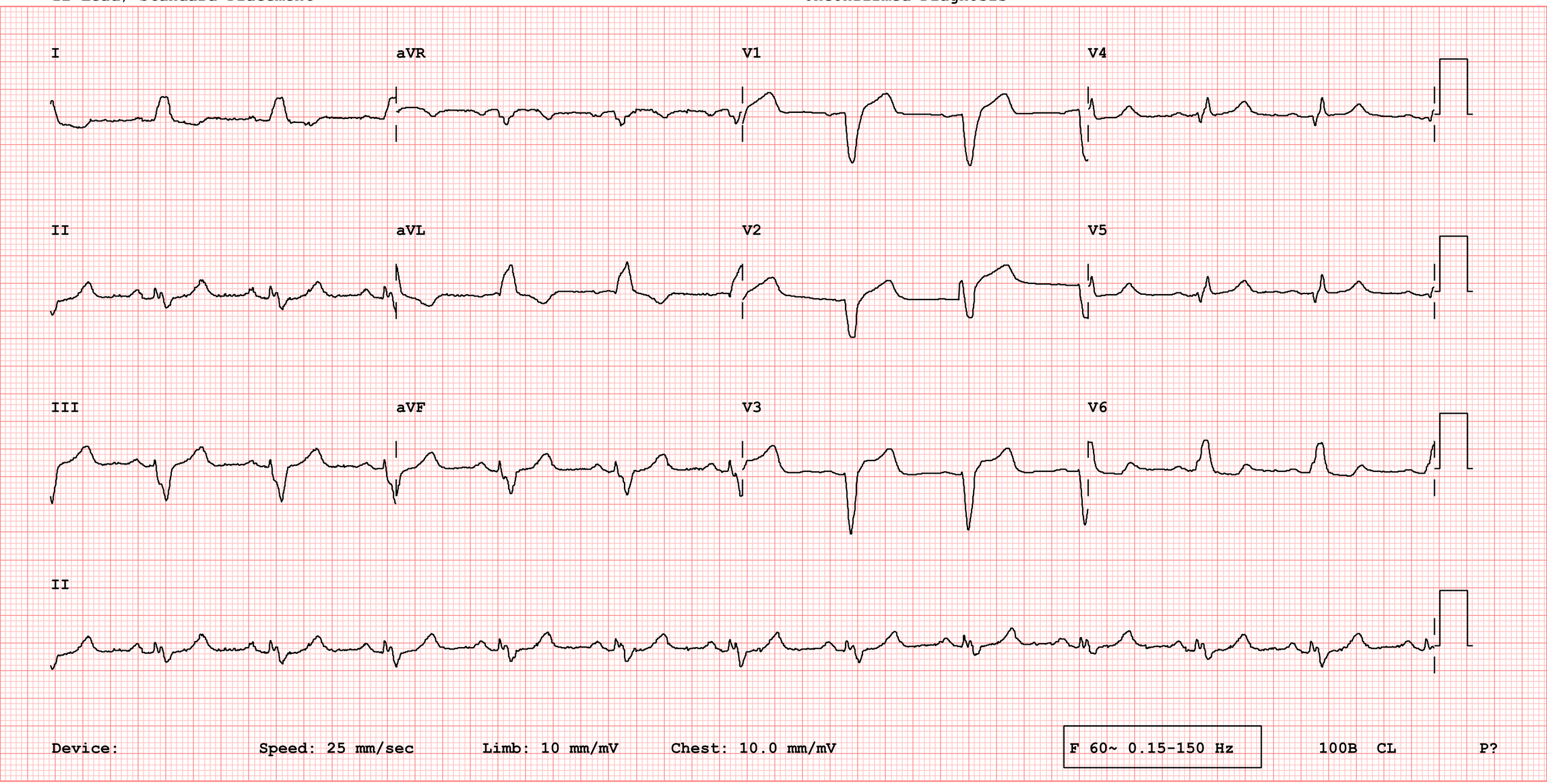
CHINTHAPALLI KISTAIAH 12/10/2020 14:20:22

75 Years Male SRINIVASA HEART CENTRE,HNK,WGL.

Rate	72	. SINUS RHYTHM	normal P axis, V-rate 50- 99
RR	833	. LEFT BUNDLE BRANCH BLOCK	QRSd>120, broad/notched R
PR	180		
QRSD	148		
QT	443		
QTcB	485		
QTcF	471		
--AXIS--			
P	75		
QRS	-29		
T	102		

- ABNORMAL ECG -

12 Lead; Standard Placement Unconfirmed Diagnosis



Device: Speed: 25 mm/sec Limb: 10 mm/mV Chest: 10.0 mm/mV F 60~ 0.15-150 Hz 100B CL P?